TEJIDO CONECTIVO
EPIHELIAL
EPIHELIAL



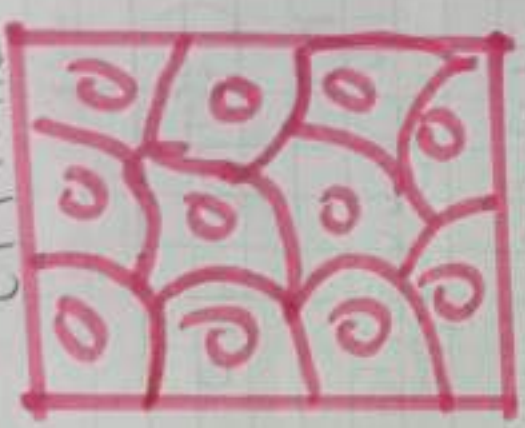

neuroso

muscular



Conectivo Conector y Extrínseco

Muscular Dile forma y tamaño a nuestras músculos

EPIHELIAL Simple Pímetro mono

neuroso manda ordenes a neuronas y suslactivos